# Implant #9 with Crown

**Background:** JV lost his front tooth due to trauma at the age of 14. Over the next several years, bone augmentation was performed and the implant was finally stabilized when his growth had nearly ceased. He received his final implant crown at the age of 18.



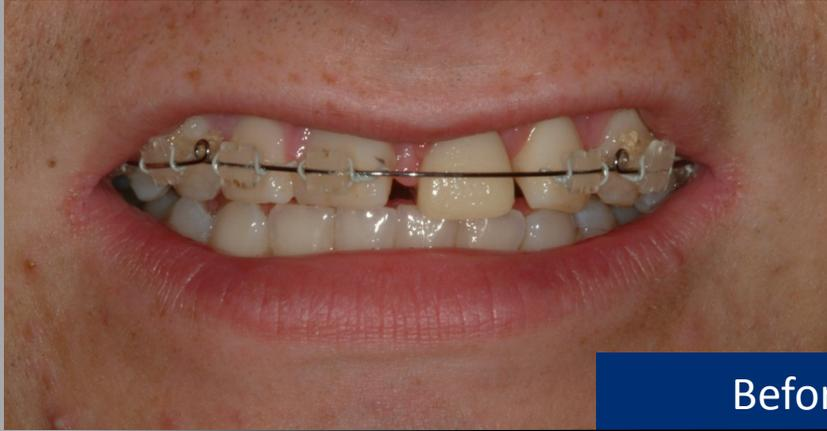

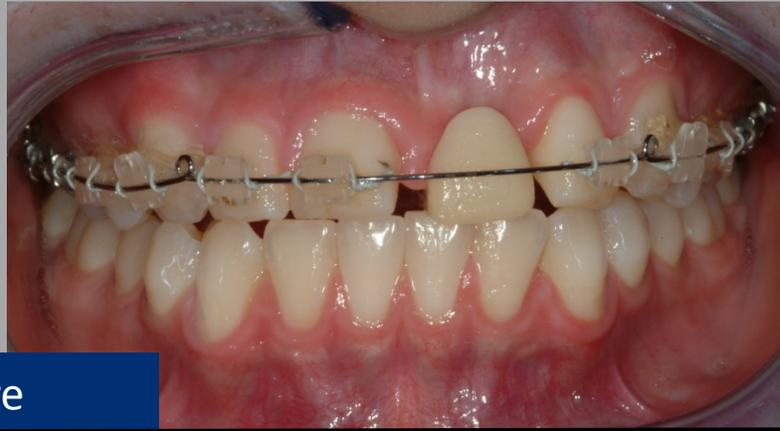

Before



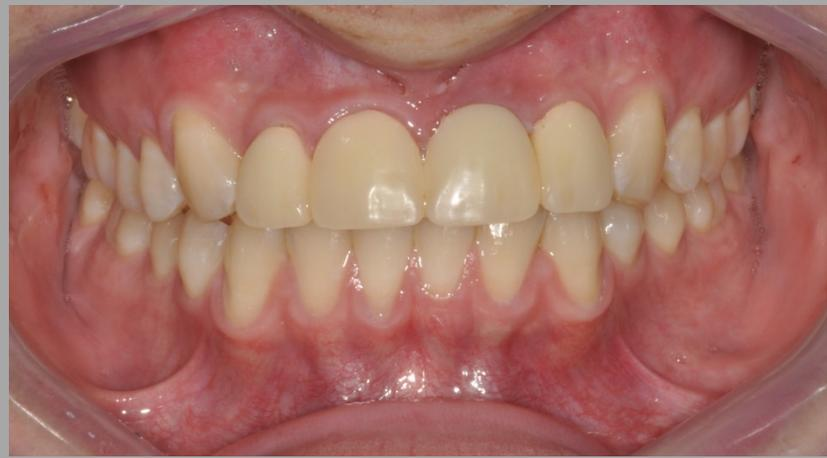

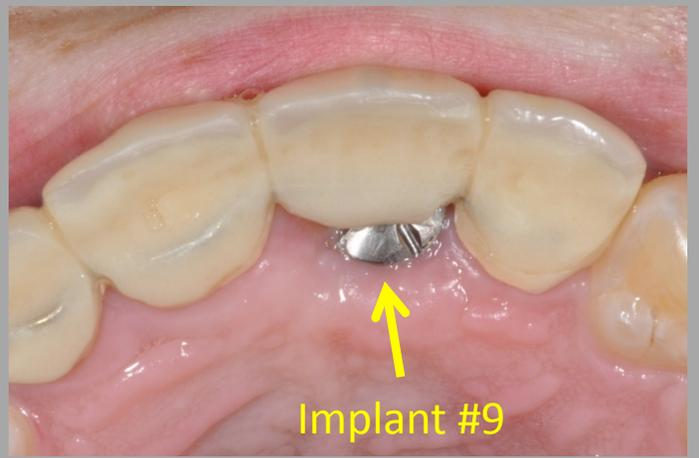

Implant #9

Temporary Bridge #7-10 while implant #9 is integrating



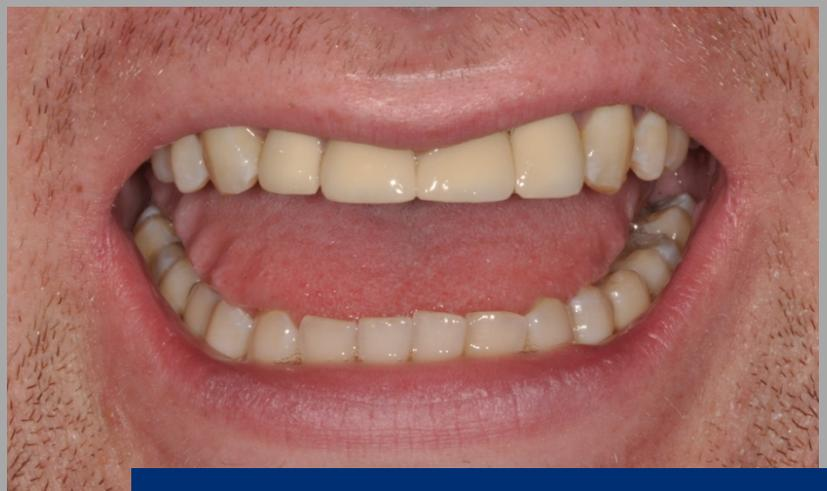

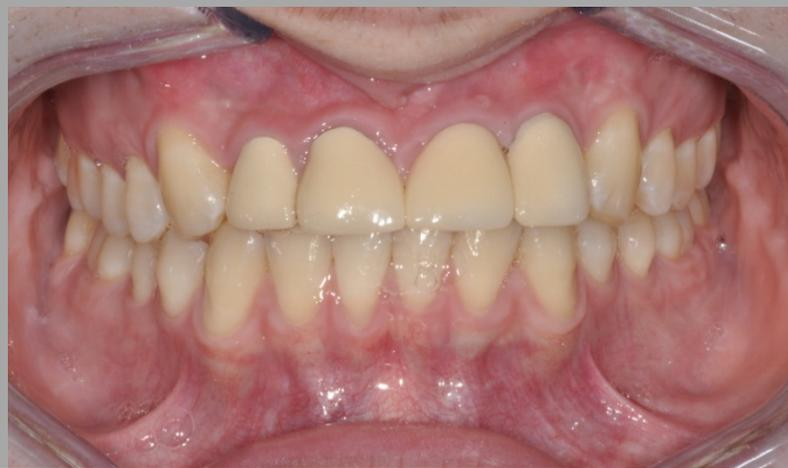

Final Implant Crown #9

**Testimonial:** "I've been seeing Dr. Kubikian for almost 3 years. I'm so happy with final implant. Thanks for everything!!!" J.V. - Ocean City, NJ