

Implant #9 with Crown

Background: ME had internal resorption on tooth #9 and required extraction.



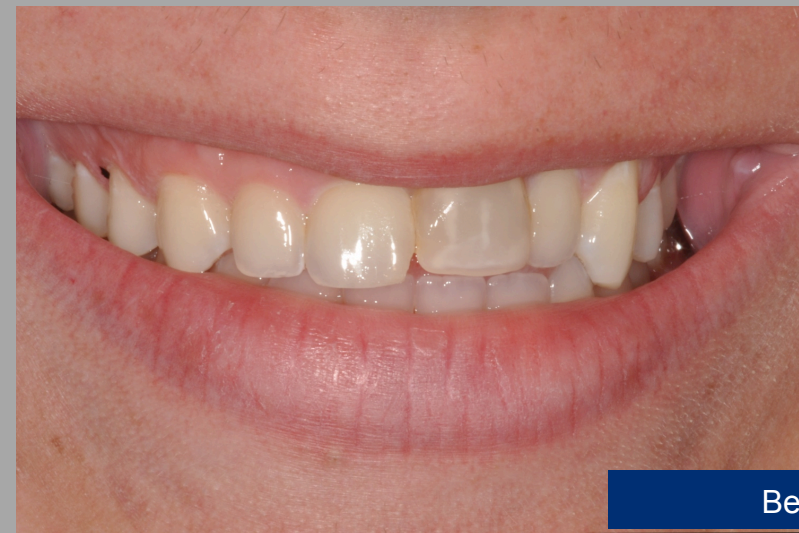

Before



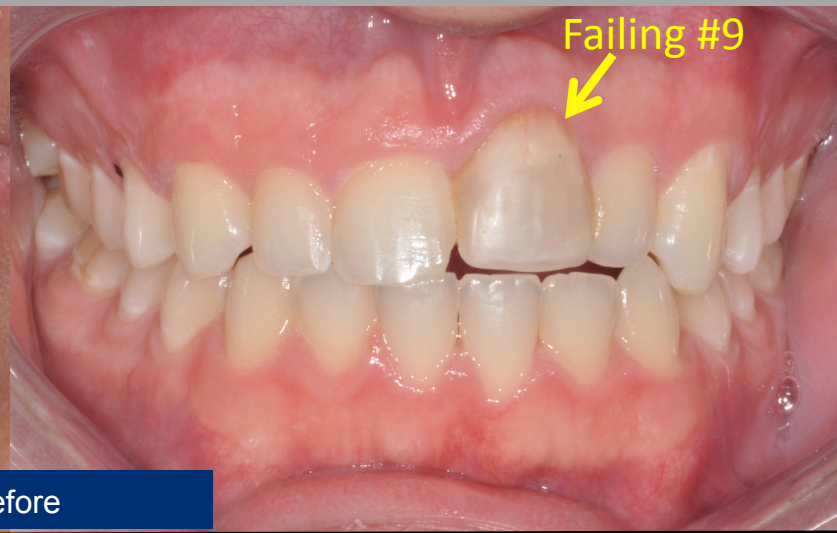

Failing #9



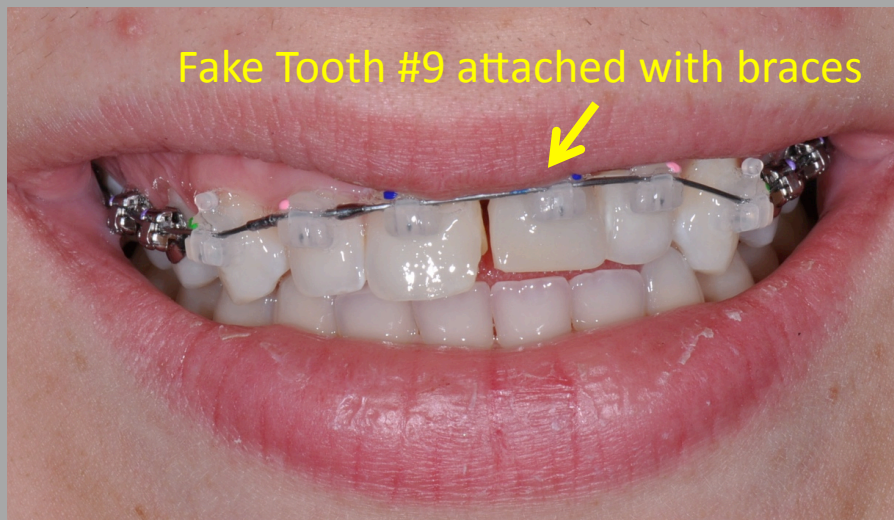

Fake Tooth #9 attached with braces

ME had braces to straighten teeth and a fake tooth was attached as #9



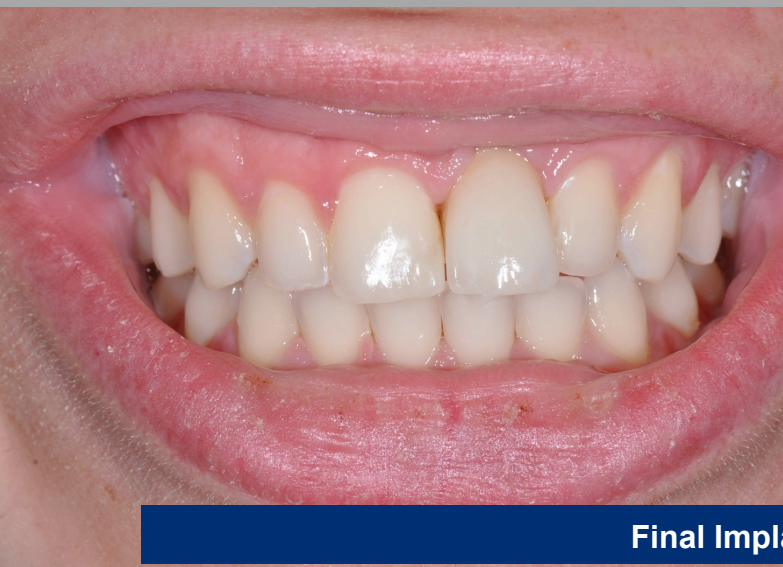

Final Implant Crown #9



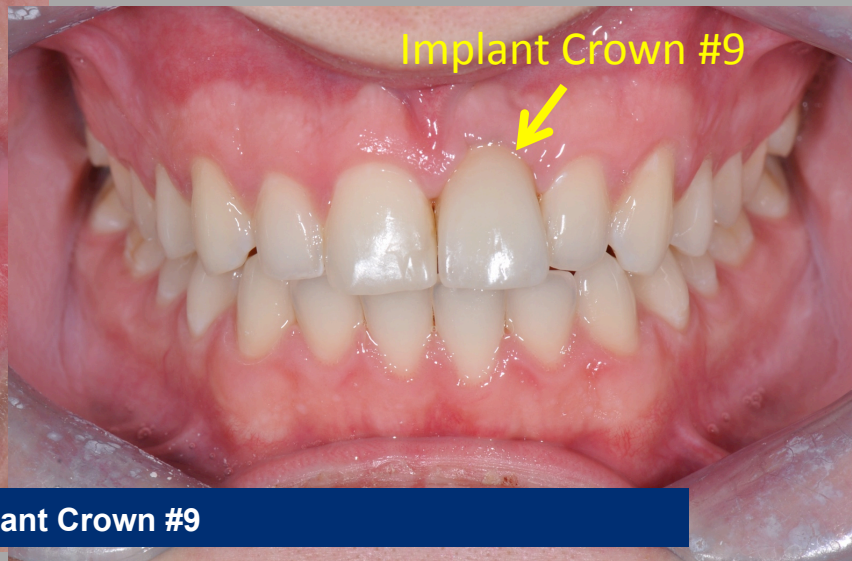

Implant Crown #9

Testimonial: "Thank you Dr. Kubikian for taking so much time to make sure that my tooth looked good. I'm obviously very happy!" M.E. - Berlin, NJ